Sanger Colony: MANH

# Abnormal Findings: None.

# **EYE** Phenotype

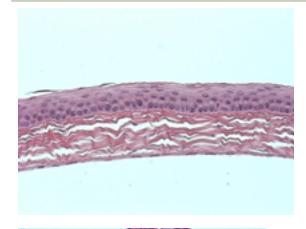

#### Cornea:

6/6. Normal corneal epithelium, stroma, and endothelium.

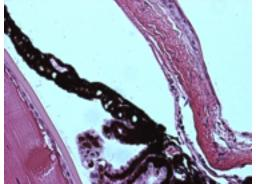

### Anterior chamber:

**6/6.** The anterior chamber was of normal depth without cells, and the angle appeared open.

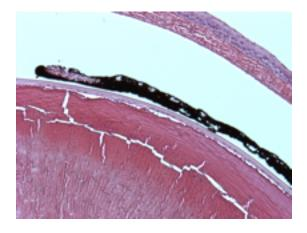

#### Iris:

6/6. The iris showed normal pigmentation without rubeosis or pupillary membranes.

Sanger Colony: MANH



### Lens:

**6/6.** No cataract was observed.

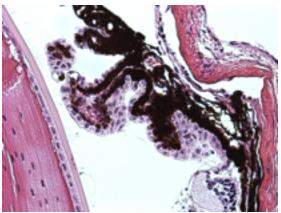

# Ciliary body:

6/6. Normal stroma, pigmented and nonpigmented layers were present along with cilia.

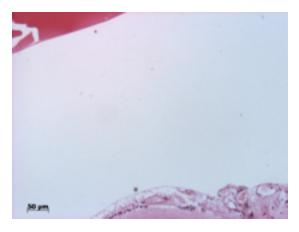

### Vitreous:

6/6. No abnormal opacities or cells.

Sanger Colony: MANH

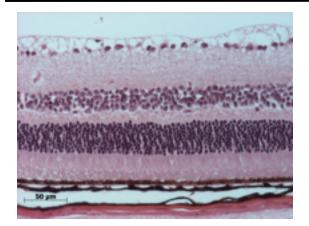

#### Retina:

6/6. The retinal ganglion, inner nuclear and photoreceptor layers are normal.

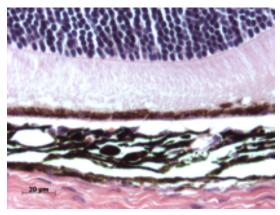

# Retinal pigment epithelium and Choroid:

6/6. Normal pigmentation. Bruch's membrane is intact. No neovascular membranes were noted.

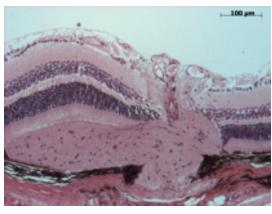

### Optic Nerve:

**6/6.** The nerve is normal in this oblique section.

Methods. 6 eyes from 3 male mice were enucleated by blunt dissection and fixed. Pupil-optic nerve sections were processed with hematoxylin and eosin, and standard images were captured under light microscopy for review.