

Gene: **Slc25a21(c)**

Genotype **-/-**

Sanger Colony: MSLC

Abnormal Findings: None.

EYE Phenotype



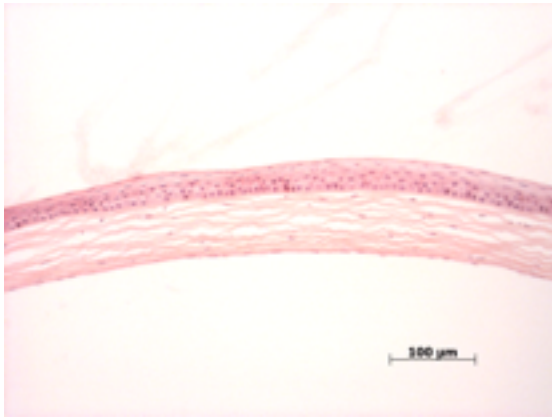

Cornea:

2/2. Normal corneal epithelium, stroma, and endothelium.



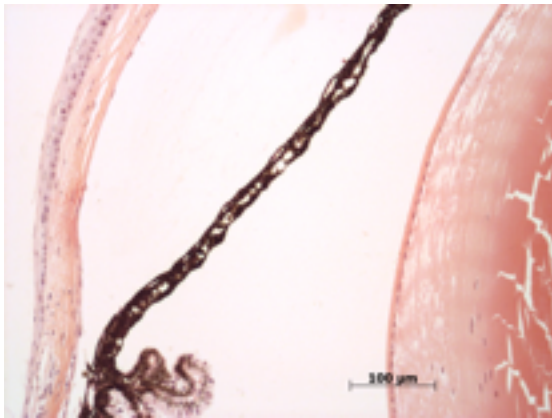

Anterior chamber:

2/2. The anterior chamber was of normal depth without cells, and the angle appeared open.



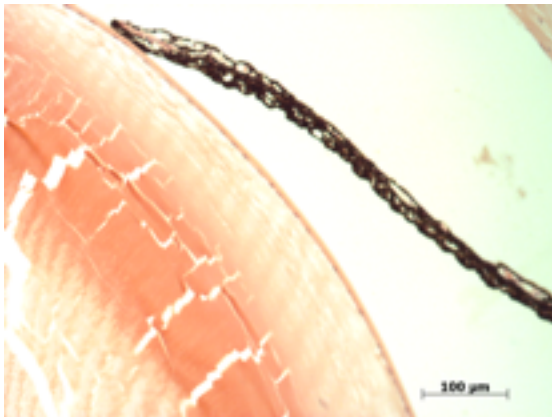

Iris:

2/2. The iris showed normal pigmentation without rubeosis or pupillary membranes.

Gene: **Slc25a21(c)**

Genotype -/-

Sanger Colony: MSLC



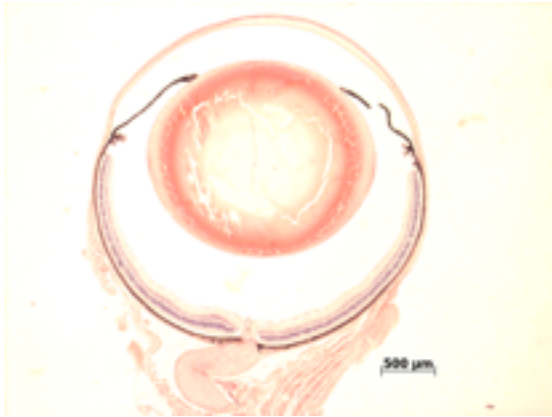

Lens:

2/2. No cataract was observed.



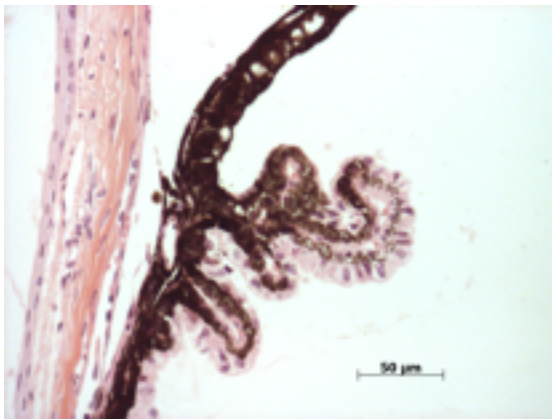

Ciliary body:

2/2. Normal stroma, pigmented and nonpigmented layers were present along with cilia.



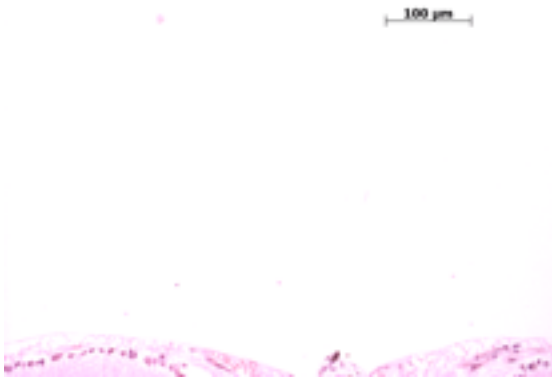

Vitreous:

2/2. No abnormal opacities or cells.

Gene: **Slc25a21(c)**

Genotype **-/-**

Sanger Colony: MSLC



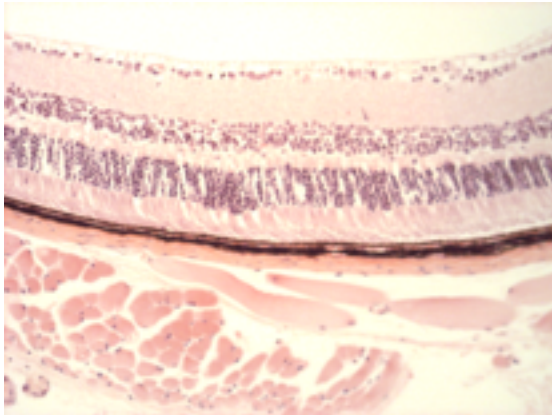

Retina:

2/2. The retinal ganglion, inner nuclear and photoreceptor layers are normal.



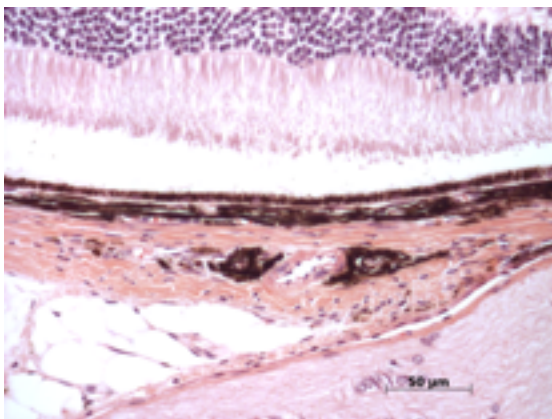

Retinal pigment epithelium and Choroid:

2/2. Normal pigmentation. Bruch's membrane is intact. No neovascular membranes were noted.



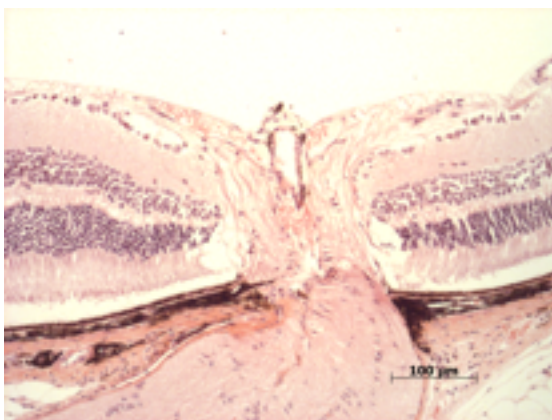

Optic Nerve:

2/2. The nerve is normal.

Methods. 2 eyes from 1 male mouse were enucleated by blunt dissection and fixed. Pupil-optic nerve sections were processed with hematoxylin and eosin, and standard images were captured under light microscopy for review.