Abnormal Findings: None.

EYE Phenotype



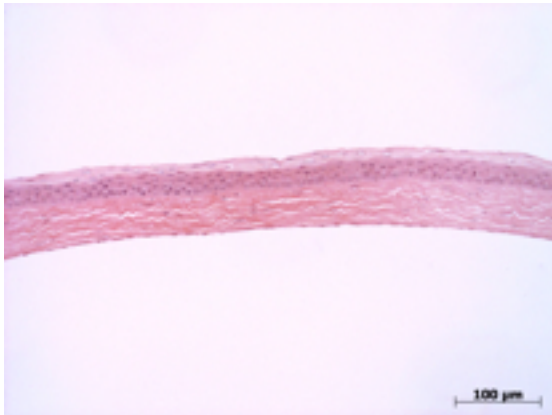

Cornea:

4/4. Normal corneal epithelium, stroma, and endothelium.



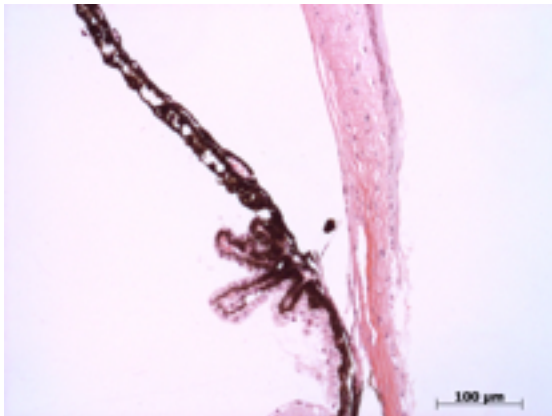

Anterior chamber:

4/4. The anterior chamber was of normal depth without cells, and the angle appeared open.



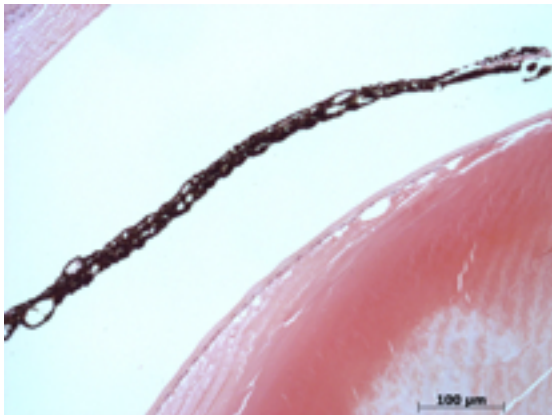

Iris:

4/4. The iris showed normal pigmentation without rubeosis or pupillary membranes.



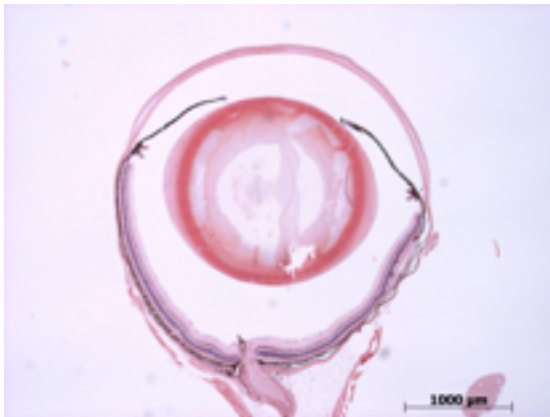

Lens:

4/4. No cataract was observed.



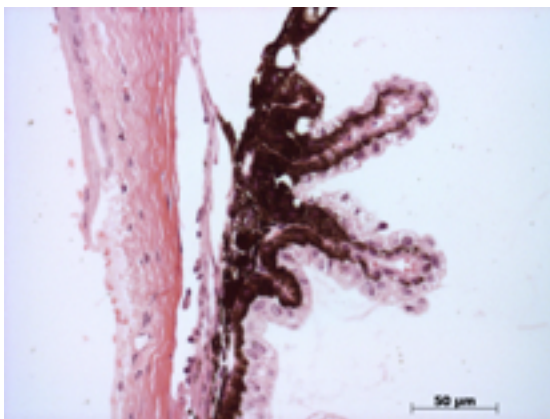

Ciliary body:

4/4. Normal stroma, pigmented and nonpigmented layers were present along with cilia.



Vitreous:

4/4. No abnormal opacities or cells.

Sanger Colony: MAIT



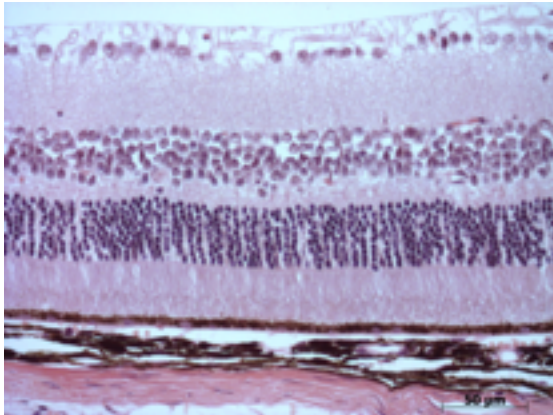

Retina:

4/4. The retinal ganglion, inner nuclear and photoreceptor layers are normal.



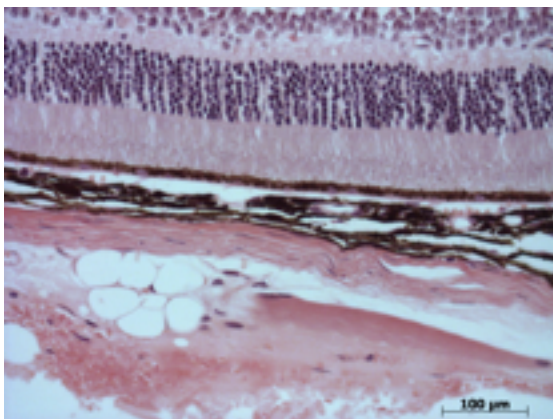

Retinal pigment epithelium and Choroid:

4/4. Normal pigmentation. Bruch's membrane is intact. No neovascular membranes were noted.



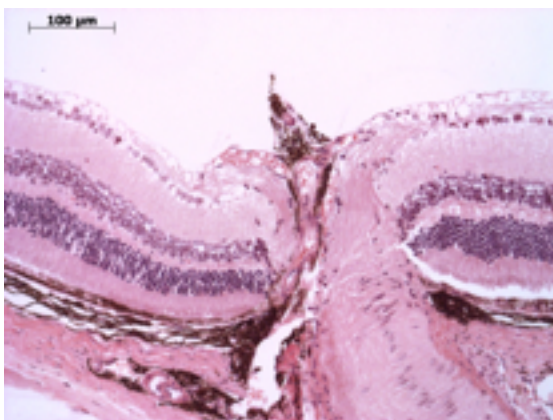

Optic Nerve:

4/4. The nerve is normal.

Methods. 4 eyes from 2 male mice were enucleated by blunt dissection and fixed. Pupil-optic nerve sections were processed with hematoxylin and eosin, and standard images were captured under light microscopy for review.