

Gene: **Slc5a6**

Genotype **+/-**

Sanger Colony: MCXQ

Abnormal Findings: None.

EYE Phenotype



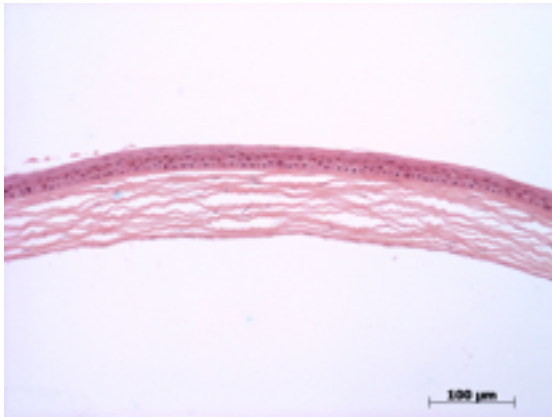

Cornea:

6/6. Normal corneal epithelium, stroma, and endothelium.



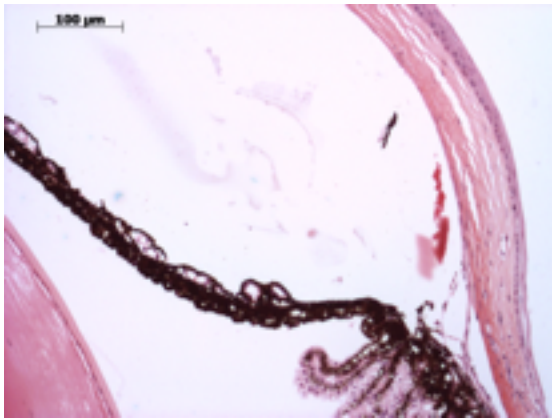

Anterior chamber:

6/6. The anterior chamber was of normal depth without cells, and the angle appeared open.



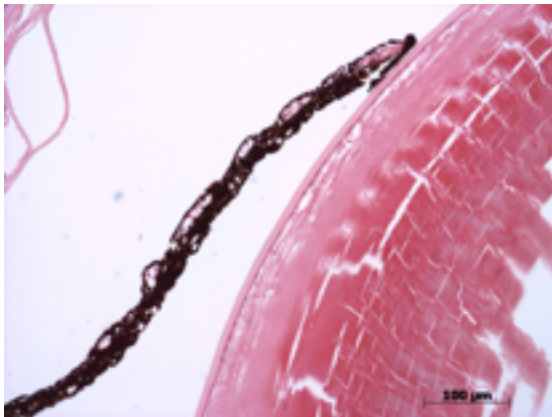

Iris:

6/6. The iris showed normal pigmentation without rubeosis or pupillary membranes.

Gene: **Slc5a6**

Genotype **+/-**

Sanger Colony: MCXQ



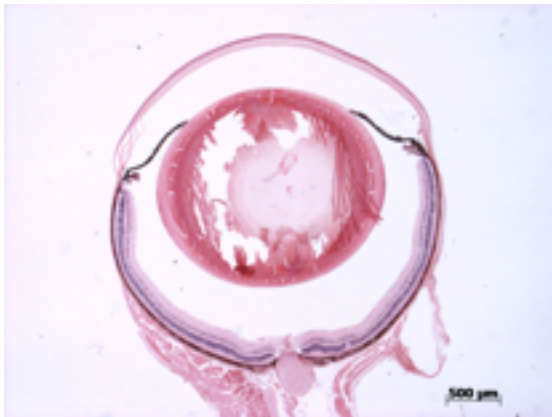

Lens:

6/6. No cataract was observed.



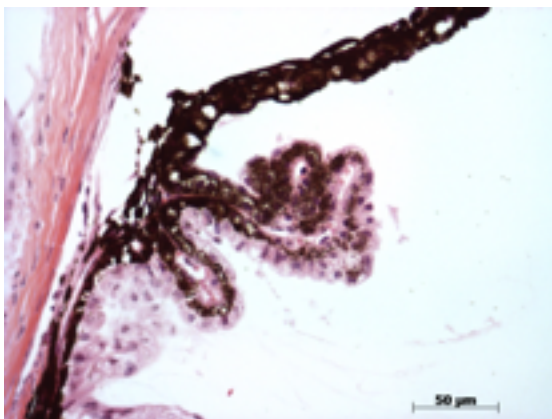

Ciliary body:

6/6. Normal stroma, pigmented and nonpigmented layers were present along with cilia.



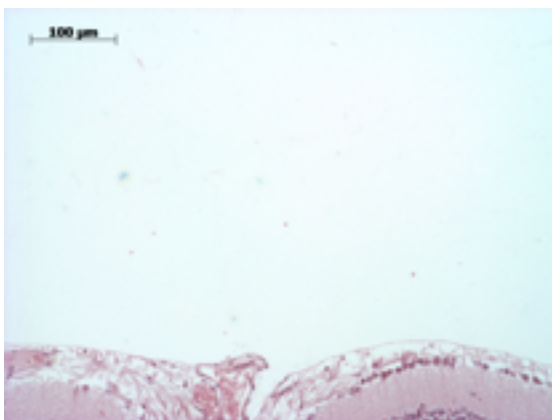

Vitreous:

6/6. No abnormal opacities or cells.



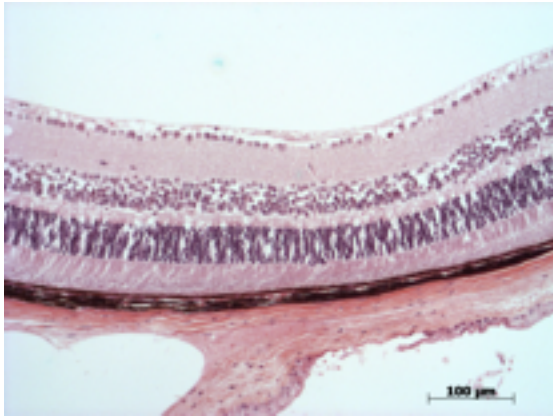

Retina:

6/6. The retinal ganglion, inner nuclear and photoreceptor layers are normal.



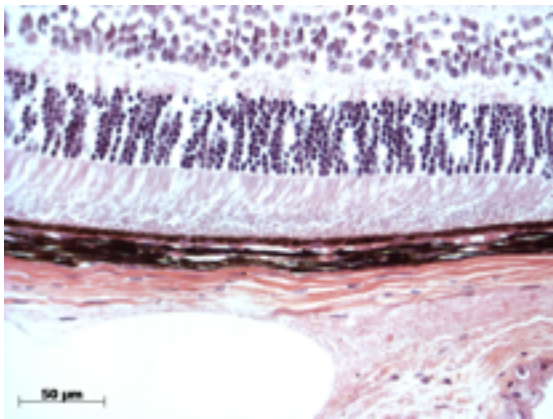

Retinal pigment epithelium and Choroid:

6/6. Normal pigmentation. Bruch's membrane is intact. No neovascular membranes were noted.



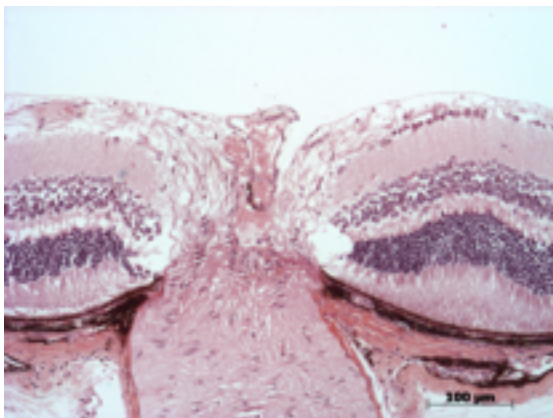

Optic Nerve:

6/6. The nerve is normal.

Methods. 6 eyes from 3 male mice were enucleated by blunt dissection and fixed. Pupil-optic nerve sections were processed with hematoxylin and eosin, and standard images were captured under light microscopy for review.